

Response to: 'Ultrasonographic salivary gland evaluation in systemic sclerosis: is sicca syndrome secondary to an authentic overlap syndrome or another specific fibrotic manifestation of the disease?' by Coiffier *et al*

We would like to thank Coiffier and colleagues for their attention to our paper.^{1,2}

Dryness in systemic sclerosis (SSc) may result from salivary gland fibrosis secondary to the disease or Sjögren's syndrome associated with SSc, especially in patients with anticentromere antibodies, or both mechanisms. Ultrasound of the major salivary glands is a simple, rapid and non-invasive assessment tool. Correlated to biopsy, it could provide pathophysiological evidence in favour of either of these hypotheses.

We look forward to the study proposed by the authors.

Marion Couderc ,¹ **Jean-Jacques Dubost** ²

¹Rheumatology department, CHU Gabriel-Montpied, Clermont-Ferrand, France

²CHU Clermont-Ferrand, Clermont-Ferrand, France

Correspondence to Marion Couderc, Rheumatology, CHU Gabriel-Montpied, Clermont-Ferrand 63000, France; mcouderc@chu-clermontferrand.fr

Handling editor Josef S Smolen

Competing interests None declared.

Patient consent for publication Not required.

Provenance and peer review Commissioned; internally peer reviewed.

© Author(s) (or their employer(s)) 2020. No commercial re-use. See rights and permissions. Published by BMJ.



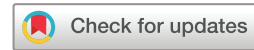

To cite Couderc M, Dubost J-J. *Ann Rheum Dis* 2020;**79**:e161.

Received 29 July 2019

Accepted 29 July 2019

Published Online First 7 August 2019



► <http://dx.doi.org/10.1136/annrheumdis-2019-215972>

Ann Rheum Dis 2020;**79**:e161. doi:10.1136/annrheumdis-2019-215991

ORCID iDs

Marion Couderc <http://orcid.org/0000-0002-2001-1132>

Jean-Jacques Dubost <http://orcid.org/0000-0001-7415-6962>

REFERENCES

- 1 Couderc M, Tournadre A, Mathieu S, *et al*. Do the salivary glands of patients with systemic sclerosis show ultrasonographic modifications suggestive of Sjögren's syndrome? *Ann Rheum Dis* 2020;**79**:e137.
- 2 Coiffier G, Jousse-Joulin S, Cornec D, *et al*. Ultrasonographic salivary gland evaluation in systemic sclerosis: is sicca syndrome secondary to an authentic overlap syndrome or another specific fibrotic manifestation of the disease? *Ann Rheum Dis* 2020;**79**:e160.